

2023 AIRP Course in Hong Kong

26th – 28th May 2023 Hong Kong Academy of Medicine Jockey Club Building, Hong Kong SAR, China

Subspecialty Focus:
Breast Imaging
Musculoskeletal Imaging
Pediatric Radiology

The renowned, unique training course for the pathophysiologic understanding of disease as the basis for radiologic interpretation

Stay tuned and learn more at airp.org and hkcr.org



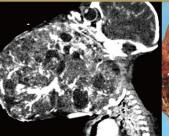

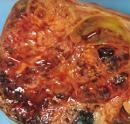

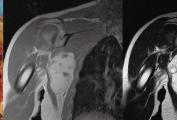

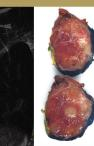

Dr. Lilian Leong (Hong Kong) Dr. Mark D. Murphey (USA)

Key Speakers



Dr. Mark D. Murphev MD. FACR (Physician-in-Chief, AIRP & Chief in Musculoskeletal Imaging)

Dr. Mark D. Murphey has been an academic radiologist over 30 years and has directed all of his scholarly activities to his subspecialty of musculoskeletal imaging. In his early years at the University of Kansas. he published the first article on MRI of the sacroiliac joint. In 1993, Dr. Murphey moved to the Armed Forces Institute of Pathology (AFIP), which provided a unique opportunity to understand the pathologic basis of a disease's radiologic appearance. In 2010-2011, Dr. Murphey was instrumental in the transition from the AFIP to the ACR Institute for Radiologic Pathology (AIRP) as a program of the American College of Radiology (ACR). Dr. Murphey is currently the Physician-in-Chief of the AIRP and the chief of Musculoskeletal imaging. In his tenure at the AFIP and the AIRP he has particularly emphasized research on the imaging appearance of musculoskeletal tumors. Dr. Murphev has published 152 peer reviewed articles, 170 abstracts, 27 books and book chapters, 72 scientific exhibits and given 700 national and international presentations.

Dr. Murphey's academic career has been extraordinarily fulfilling, and he hopes that his efforts have broadened our knowledge and understanding of the imaging of musculoskeletal disease.



Prof. Jennifer A. Harvey M.D. FACR (Chief in Breast Imaging)

Jennifer Harvey is the Dr. Stanley M. Rogoff & Dr. Raymond Gramiak Professor and Chair of Imaging Sciences at the University of Rochester. She previously served as Professor of Radiology at the University of Virginia Health System where she led the division of Breast Imaging and the Breast Care Program. She serves as section head for breast imaging for the AIRP.

She is the author of "Making the Diagnosis: A Practical Approach to Breast Imaging" that has sold more than 2000 copies and has been translated into 4 different languages. Her research interest is the association of mammographic density and breast cancer risk as well as predication of breast cancer risk through modeling. She has more than 80 peer reviewed publications and has given national and international invited lectures at more than 100 meetings.



Dr. Laureen M. Sena (Pediatric Radiology)

Laureen M. Sena, MD is a lecturer of congenital heart disease in the pediatric and cardiac sections for the ACR Institute of Radiologic Pathology in Silver Spring, Maryland. She holds as academic appointment as an Associate Professor of Radiology in the pediatric and thoracic divisions in the department of radiology of University of Massachusetts Memorial Medical Center in Worcester Massachusetts. Dr. Sena received her Bachelor of Science at Simmons College in 1983, medical degree at Medical College of Pennsylvania in 1990 and completed residency training in Diagnostic Radiology at University of Massachusetts Medical Center in 1995 followed by subspecialty training from 1995-97 in Pediatric Radiology at the Hospital for Sick Children in Toronto, Ontario. Dr. Sena worked as a staff pediatric radiologist at Boston Children's Hospital until 2016 with a focus on MR and CT imaging of congenital heart disease, and now works as a pediatric radiologist and plays a key role in developing the Cardiac MRI service for adults and children at UMass Memorial Medical Center in Worcester Massachusetts.

COURSE SCHEDULE

26th May 2023 (Friday)

0800 - 1230 Musculoskeletal Imaging 0800 - 0845 Imaging of Stress Fractures Mark D. MURPHEY, M.D., F.A.C.R. 0845 - 0930 Alphabet Soup: Cystic Lesions of Bone Mark D. MURPHEY, M.D., F.A.C.R. 0930 - 1000 COFFEE BREAK 1000 - 1015 OPENING 1015 - 1100 Imaging of Soft Tissue Tumors: A Systematic Approach Mark D. MURPHEY, M.D., F.A.C.R. 1100 - 1145 MR Imaging of the Rotator Cuff Mark D. MURPHEY, M.D., F.A.C.R. 1145 - 1230 MR Imaging of the Shoulder: Instability Mark D. MURPHEY, M.D., F.A.C.R. 1230 - 1400 LUNCH 1400 - 1730 Pediatric Radiology 1400 - 1445 Congenital Heart Disease (CHD) Seminar − Simple Left to Right Shunts Laureen M. SENA, M.D. 1530 - 1600 COFFEE BREAK 1600 - 1645 CHD Cyanotic Lesions Part 1 Laureen M. SENA, M.D. 1735 - 1745 CLOSING REMARKS			
Alphabet Soup: Cystic Lesions of Bone Mark D. MURPHEY, M.D., F.A.C.R. 0930 - 1000 COFFEE BREAK 1000 - 1015 OPENING 1015 - 1100 Imaging of Soft Tissue Tumors: A Systematic Approach Mark D. MURPHEY, M.D., F.A.C.R. 1100 - 1145 MR Imaging of the Rotator Cuff Mark D. MURPHEY, M.D., F.A.C.R. 1145 - 1230 MR Imaging of the Shoulder: Instability Mark D. MURPHEY, M.D., F.A.C.R. 1230 - 1400 LUNCH ** 1400 - 1730 Pediatric Radiology 1400 - 1445 Congenital Heart Disease (CHD) Seminar — Simple Left to Right Shunts Laureen M. SENA, M.D. 1445 - 1530 Segmental Approach to Congenital Heart Disease 1600 - 1645 CHD Cyanotic Lesions Part 1 Laureen M. SENA, M.D. 1645 - 1730 CHD Cyanotic Lesions Part 2 Laureen M. SENA, M.D.	0800 - 1230	Musculoskeletal Imaging	
1000 - 1015 OPENING 1015 - 1100 Imaging of Soft Tissue Tumors: A Systematic Approach Mark D. MURPHEY, M.D., F.A.C.R. 1100 - 1145 MR Imaging of the Rotator Cuff Mark D. MURPHEY, M.D., F.A.C.R. 1145 - 1230 MR Imaging of the Shoulder: Instability Mark D. MURPHEY, M.D., F.A.C.R. 1230 - 1400 LUNCH ▼●↑ 1400 - 1730 Pediatric Radiology 1400 - 1445 Congenital Heart Disease (CHD) Seminar − Simple Left to Right Shunts Laureen M. SENA, M.D. 1445 - 1530 Segmental Approach to Congenital Heart Disease Laureen M. SENA, M.D. 1530 - 1600 COFFEE BREAK ● 1600 - 1645 CHD Cyanotic Lesions Part 1 Laureen M. SENA, M.D. 1645 - 1730 CHD Cyanotic Lesions Part 2 Laureen M. SENA, M.D.	0800 - 0845	Imaging of Stress Fractures	Mark D. MURPHEY, M.D., F.A.C.R.
1000 - 1015 OPENING 1015 - 1100 Imaging of Soft Tissue Tumors: A Systematic Approach Mark D. MURPHEY, M.D., F.A.C.R. 1100 - 1145 MR Imaging of the Rotator Cuff Mark D. MURPHEY, M.D., F.A.C.R. 1145 - 1230 MR Imaging of the Shoulder: Instability Mark D. MURPHEY, M.D., F.A.C.R. 1230 - 1400 LUNCH ▼●↑ 1400 - 1730 Pediatric Radiology 1400 - 1445 Congenital Heart Disease (CHD) Seminar − Simple Left to Right Shunts Laureen M. SENA, M.D. 1445 - 1530 Segmental Approach to Congenital Heart Disease Laureen M. SENA, M.D. 1530 - 1600 COFFEE BREAK ● 1600 - 1645 CHD Cyanotic Lesions Part 1 Laureen M. SENA, M.D. 1645 - 1730 CHD Cyanotic Lesions Part 2 Laureen M. SENA, M.D.	0845 - 0930	Alphabet Soup: Cystic Lesions of Bone	Mark D. MURPHEY, M.D., F.A.C.R.
1015 - 1100 Imaging of Soft Tissue Tumors: A Systematic Approach Mark D. MURPHEY, M.D., F.A.C.R. 1100 - 1145 MR Imaging of the Rotator Cuff MR Imaging of the Shoulder: Instability Mark D. MURPHEY, M.D., F.A.C.R. 1230 - 1400 LUNCH ▼●↑ 1400 - 1730 Pediatric Radiology 1400 - 1445 Congenital Heart Disease (CHD) Seminar − Simple Left to Right Shunts Laureen M. SENA, M.D. 1530 - 1600 COFFEE BREAK ● 1600 - 1645 CHD Cyanotic Lesions Part 1 Laureen M. SENA, M.D. 1645 - 1730 CHD Cyanotic Lesions Part 2 Laureen M. SENA, M.D.	0930 - 1000	COFFEE BREAK 🍅	
MR Imaging of the Rotator Cuff MR Imaging of the Shoulder: Instability Mark D. MURPHEY, M.D., F.A.C.R. MR Imaging of the Shoulder: Instability Mark D. MURPHEY, M.D., F.A.C.R. LUNCH *** 1230 - 1400 LUNCH *** Pediatric Radiology 1400 - 1445 Congenital Heart Disease (CHD) Seminar – Simple Left to Right Shunts Laureen M. SENA, M.D. 1445 - 1530 Segmental Approach to Congenital Heart Disease Laureen M. SENA, M.D. 1530 - 1600 COFFEE BREAK ** 1600 - 1645 CHD Cyanotic Lesions Part 1 Laureen M. SENA, M.D. 1645 - 1730 CHD Cyanotic Lesions Part 2 Laureen M. SENA, M.D.	1000 - 1015	OPENING	
MR Imaging of the Shoulder: Instability Mark D. MURPHEY, M.D., F.A.C.R. 1230 - 1400 LUNCH Total Pediatric Radiology 1400 - 1445 Congenital Heart Disease (CHD) Seminar − Simple Left to Right Shunts Laureen M. SENA, M.D. 1445 - 1530 Segmental Approach to Congenital Heart Disease Laureen M. SENA, M.D. 1530 - 1600 COFFEE BREAK CHD Cyanotic Lesions Part 1 Laureen M. SENA, M.D. 1645 - 1730 CHD Cyanotic Lesions Part 2 Laureen M. SENA, M.D.	1015 - 1100	Imaging of Soft Tissue Tumors: A Systematic Approach	Mark D. MURPHEY, M.D., F.A.C.R.
1230 - 1400 LUNCH TOTAL 1400 - 1730 Pediatric Radiology 1400 - 1445 Congenital Heart Disease (CHD) Seminar – Simple Left to Right Shunts Laureen M. SENA, M.D. 1445 - 1530 Segmental Approach to Congenital Heart Disease Laureen M. SENA, M.D. 1530 - 1600 COFFEE BREAK TOTAL 1600 - 1645 CHD Cyanotic Lesions Part 1 Laureen M. SENA, M.D. 1645 - 1730 CHD Cyanotic Lesions Part 2 Laureen M. SENA, M.D.	1100 - 1145	MR Imaging of the Rotator Cuff	Mark D. MURPHEY, M.D., F.A.C.R.
1400 - 1730Pediatric Radiology1400 - 1445Congenital Heart Disease (CHD) Seminar – Simple Left to Right ShuntsLaureen M. SENA, M.D.1445 - 1530Segmental Approach to Congenital Heart DiseaseLaureen M. SENA, M.D.1530 - 1600COFFEE BREAK 1600 - 1645CHD Cyanotic Lesions Part 1Laureen M. SENA, M.D.1645 - 1730CHD Cyanotic Lesions Part 2Laureen M. SENA, M.D.	1145 - 1230	MR Imaging of the Shoulder: Instability	Mark D. MURPHEY, M.D., F.A.C.R.
1400 - 1445 Congenital Heart Disease (CHD) Seminar – Simple Left to Right Shunts Laureen M. SENA, M.D. 1445 - 1530 Segmental Approach to Congenital Heart Disease Laureen M. SENA, M.D. 1530 - 1600 COFFEE BREAK CHD Cyanotic Lesions Part 1 Laureen M. SENA, M.D. 1645 - 1730 CHD Cyanotic Lesions Part 2 Laureen M. SENA, M.D.	1230 - 1400	LUNCH TO!	
1445 - 1530 Segmental Approach to Congenital Heart Disease Laureen M. SENA, M.D. 1530 - 1600 COFFEE BREAK 1600 - 1645 CHD Cyanotic Lesions Part 1 Laureen M. SENA, M.D. 1645 - 1730 CHD Cyanotic Lesions Part 2 Laureen M. SENA, M.D.	1400 - 1730	Pediatric Radiology	
1530 - 1600 COFFEE BREAK 1600 - 1645 CHD Cyanotic Lesions Part 1 Laureen M. SENA, M.D. 1645 - 1730 CHD Cyanotic Lesions Part 2 Laureen M. SENA, M.D.	1400 - 1445	Congenital Heart Disease (CHD) Seminar – Simple Left to Right Shunts	Laureen M. SENA, M.D.
1600 - 1645 CHD Cyanotic Lesions Part 1 Laureen M. SENA, M.D. 1645 - 1730 CHD Cyanotic Lesions Part 2 Laureen M. SENA, M.D.	1445 - 1530	Segmental Approach to Congenital Heart Disease	Laureen M. SENA, M.D.
1645 - 1730 CHD Cyanotic Lesions Part 2 Laureen M. SENA, M.D.	1530 - 1600	COFFEE BREAK 🍅	
	1600 - 1645	CHD Cyanotic Lesions Part 1	Laureen M. SENA, M.D.
1735 - 1745 CLOSING REMARKS	1645 - 1730	CHD Cyanotic Lesions Part 2	Laureen M. SENA, M.D.
	1735 - 1745	CLOSING REMARKS	

27th May 2023 (Saturday)

0745 - 1215	Pediatric Radiology	
0745 - 0800	OPENING REMARKS	
0800 - 0845	Mediastinal Masses	Laureen M. SENA, M.D.
0845 - 0930	Pediatric Cardiac Tumors	Laureen M. SENA, M.D.
0930 - 1015	Pediatric Chest Radiographs with Focus on the Heart and Vasculature	Laureen M. SENA, M.D.
1015 - 1045	COFFEE BREAK ಹ	
1045 - 1130	Diffuse Lung Disease in Children	Laureen M. SENA, M.D.
1130 - 1215	Pediatric Lung Masses and Congenital Anomalies	Laureen M. SENA, M.D.
1215 - 1400	LUNCH YO!	
1400 - 1730	Breast Imaging	
1400 - 1445	Practical Approach to MRI	Jennifer A. HARVEY, M.D., F.A.C.R.
1445 - 1530	DCIS – MRI	Jennifer A. HARVEY, M.D., F.A.C.R.
1530 - 1600	COFFEE BREAK 🍎	
1600 - 1645	Invasive Lobular Carcinoma	Jennifer A. HARVEY, M.D., F.A.C.R.
1645 - 1730	When Do I Not Need to Do a Biopsy?	Jennifer A. HARVEY, M.D., F.A.C.R.
1735 - 1745	CLOSING REMARKS	

COURSE SCHEDULE

28th May 2023 (Sunday)

0745 - 1215	Breast Imaging	
0745 - 0800	OPENING REMARKS	
0800 - 0845	MRI Cases	Jennifer A. HARVEY, M.D., F.A.C.R.
0845 - 0930	Contrast-enhanced Mammography	Jennifer A. HARVEY, M.D., F.A.C.R.
0930 - 1015	Molecular Subtypes of Breast Cancer	Jennifer A. HARVEY, M.D., F.A.C.R.
1015 - 1045	COFFEE BREAK 🍎	
1045 - 1130	Management of Women with Dense Breasts	Jennifer A. HARVEY, M.D., F.A.C.R.
1130 - 1215	Post-surgical Breast	Jennifer A. HARVEY, M.D., F.A.C.R.
1215 - 1400	LUNCH YOY	
1400 - 1730	Musculoskeletal Imaging	
1400 - 1445	Imaging of the Hip	Mark D. MURPHEY, M.D., F.A.C.R.
1445 - 1530	Pitfalls in Imaging of Musculoskeletal Tumors	Mark D. MURPHEY, M.D., F.A.C.R.
1530 - 1600	COFFEE BREAK 🍎	
1600 - 1645	Musculoskeletal Tumors: Preoperative Staging	Mark D. MURPHEY, M.D., F.A.C.R.
1645 - 1730	MR Imaging of the Menisci	Mark D. MURPHEY, M.D., F.A.C.R.
1735 - 1745	CLOSING REMARKS	

^{*} The programme is subject to change without prior notice.

CME/CPD ACCREDITATION

The 3-day course is accredited by Hong Kong College of Radiologists for 21 (Cat. A) CME/CPD Credit Points. [7 points for each day]

CME/CPD credit points from other Colleges of the Hong Kong Academy of Medicine, MCHK CME Programme and Radiographers Board of Hong Kong are under application.

Please remember to register for your CME/CPD points on all days of the meeting. Programme may be subject to change.

INDUSTRY SUPPORT & TECHNICAL EXHIBITION

Technical Exhibition will be held concurrently with the course at Hong Kong Academy of Medicine Jockey Club Building on 26th to 28th May 2023. Exhibition spaces and other sponsorship opportunities are available. For interested parties or exhibitors, please contact the HKCR Secretariat directly:

Hong Kong College of Radiologists

Room 909, 9/F, Hong Kong Academy of Medicine Jockey Club Building,

99 Wong Chuk Hang Road, Aberdeen, Hong Kong SAR, China

Tel: (852) 2871 8788 Fax: (852) 2554 0739

Email: enquiries@hkcr.org

COURSE INFORMATION

Date: 26th – 28th May 2023 (Friday to Sunday)

07:45 - 17:45 Time:

Venue: Hong Kong Academy of Medicine Jockey Club Building.

99 Wong Chuk Hang Road, Aberdeen, HKSAR, China

香港黃竹坑道99號香港醫學專科學院賽馬會大樓

www.hkam.org.hk



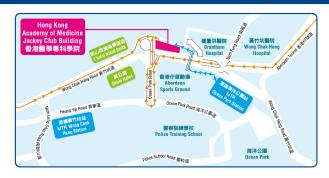

REGISTRATION

Online Registration



Registration is available only through Online Registration System, Scan the QR Code or go to web link below: https://www.seamless-reg.com/comp rea/AIRP/

Registration Fee

Discounted Rate for Early Bird Registration (Before 6th April 2023)	HKD 4,500
Full Registration	HKD 5,500

Registration fees for delegates include a copy of programme book, coffee breaks and lunch(es) during the meeting period.

Important Information

1. The registration will not be processed or confirmed if payment is not forwarded to the **Registration Secretariat**: 2023 AIRP Course in Hong Kong Registration Secretariat

c/o Seamless Communications Company Limited

Room A04, 13/F, Manning Industrial Building, 116 – 118 How Ming Street, Kwun Tong, Kowloon, Hong Kong SAR, China

Tel: (852) 3612 4968 Email: airphk@seamlesshk.com

- 2. Registration fees depend on the date your payment is received and confirmed by the Registration Secretariat. The fees may be adjusted accordingly if the payment is not received by the relevant registration deadlines.
- 3. The registration will be completed upon settling of the payment. An official receipt will be issued after clearance of the payment.

Method of Payment

Payment of the registration fee should be made by:

- Faster Payment System (FPS) in Hong Kong Dollars (HKD)
- The payment should be settled within 2 weeks after registration.
- 🔹 Credit Card in Hong Kong Dollars (HKD) via 🥊 PayPal (VISA / MASTERCARD / AMERICAN EXPRESS/ CHINA UNIONPAY) or
- Cheque in Hong Kong Dollars (HKD) made payable to "HONG KONG COLLEGE OF RADIOLOGISTS"

For overseas delegates, personal cheques are NOT accepted.

The cheque payment (either indicating the Online Registration Number or providing a copy of the Online Registration Acknowledgement Email) should be sent to the 2023 AIRP Course in Hong Kong Registration Secretariat within 2 weeks after registration.

Cancellation Policy

Registration cancellations notified with a written notice received by Registration Secretariat on or before 25th April 2023 at 23:59 (GMT +8), will be subjected to a 25% administration fee. After this date, no refund can be made for cancellation.

A notice shall be deemed to have been received by the Registration Secretariat: if delivered personally to Registration Secretariat Office, at 09:00 (GMT +8) on the day after posting; if delivered by commercial courier, on the date and at the time that the courier's delivery receipt is signed; or, if sent by fax or email, 24 hours after transmission.

Please note that all refunds will be issued only after the course.

In the interest of safety and in accordance with the guidelines of the Hong Kong Observatory, the 2023 AIRP Course in Hong Kong will be cancelled in the event of the following adverse weather conditions and no refund will be made: -

If the black rainstorm or Typhoon Number 8 or above warning is still hoisted one hour prior to the commencement of the AIRP Course.

If the AIRP Course is cancelled due to extenuating circumstances (i.e. outbreak of diseases including highly infectious diseases causing health hazard to human lives, or from other causes [apart from adverse weather conditions] which are beyond reasonable control and could not reasonably be expected by the Hong Kong College of Radiologists), the registration fee, less the 10% bank charge and administration fee, would be reimbursed at the Hong Kong College of Radiologists' discretion. Hong Kong College of Radiologists will announce if any refund is available in due course after the announcement of the cancellation of the course.

Registration Secretariat

2023 AIRP Course in Hong Kong Registration Secretariat c/o Seamless Communications Company Limited Room A04, 13/F, Manning Industrial Building, 116-118 How Ming Street, Kwun Tong, Kowloon, Hong Kong SAR, China Tel: (852) 3612 4968 Email: airphk@seamlesshk.com

POSTAGE PAID HONG KONG 1 CHINA 中國香港

郵資已付

PERMIT NO. 特許編號 06247

Jointly Invite



Hong Kong College of Radiologists

Room 909, 9/F, Hong Kong Academy of Medicine Jockey Club Building 99 Wong Chuk Hang Road, Aberdeen, Hong Kong SAR, China www.hkcr.org



ACR Institute for Radiologic Pathology

1100 Wayne Ave., Suite 1020, Silver Spring MD 20910, United States www.airp.org